Anterior thalamic radiations – right



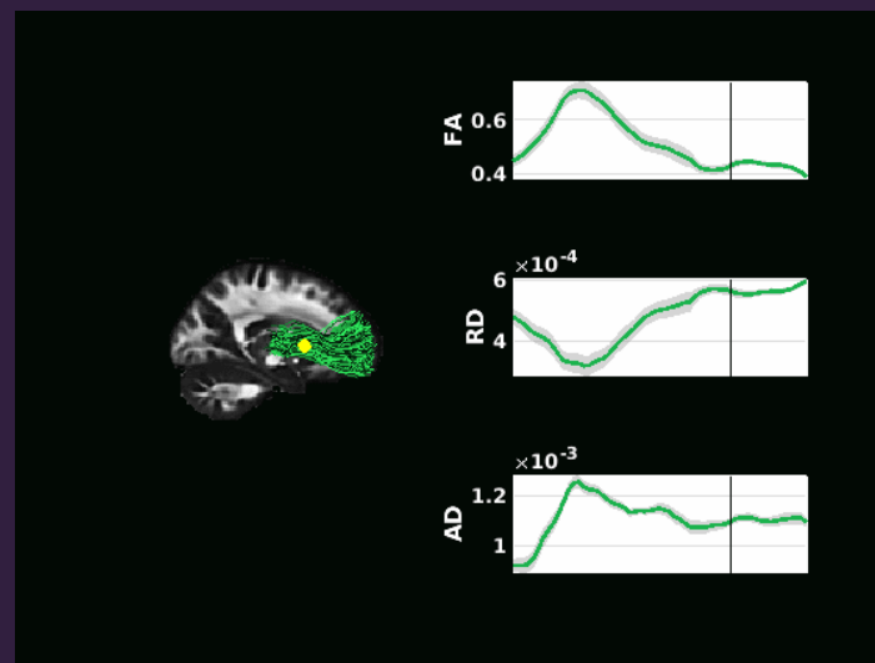

Cingulum bundle – dorsal – left



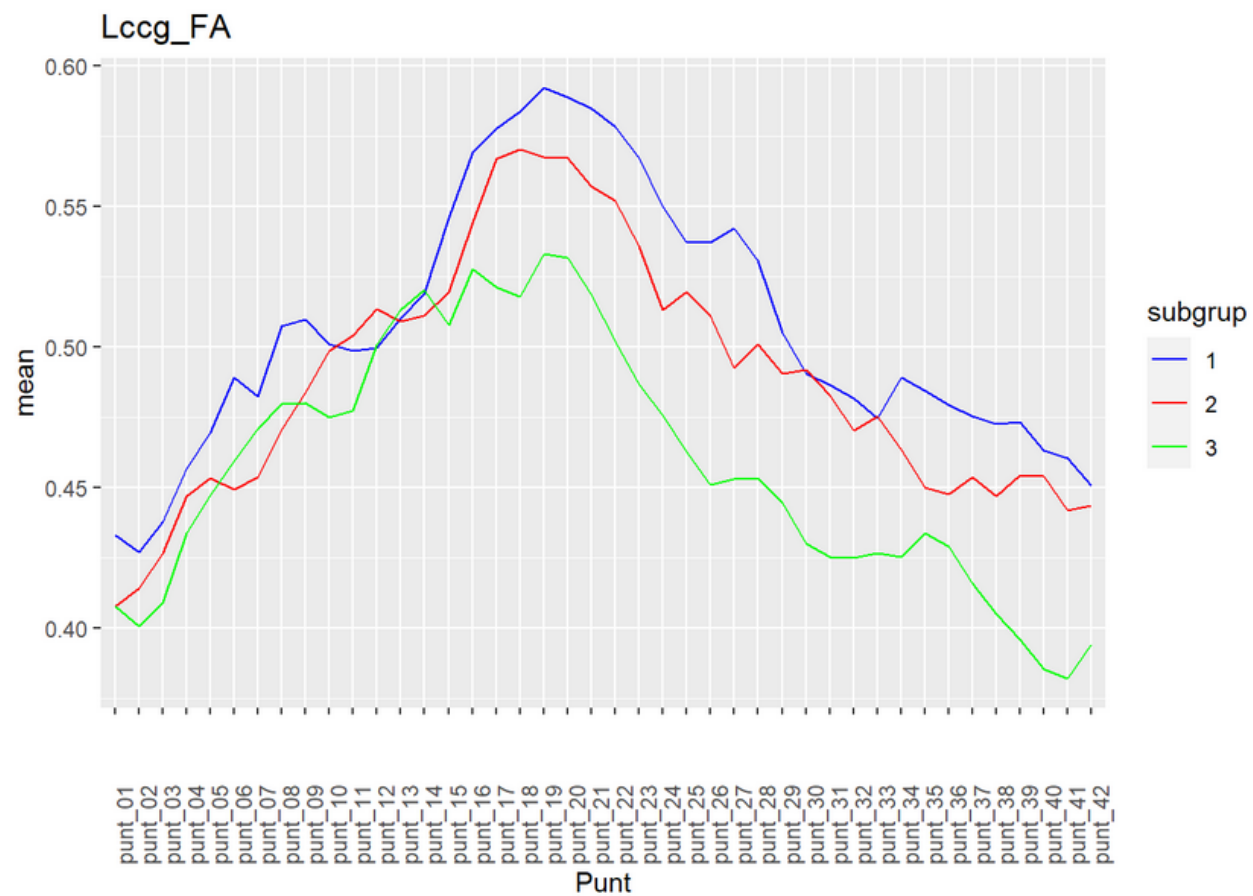

Cingulum bundle – dorsal – left

